Unknown Musculoskeletal Tumor Cases Part C Cases 21-29

James C. Wittig, MD
Orthopedic Oncologist
Sarcoma Surgeon
www.TumorSurgery.org



- 21 yo male
- Progressive pain in the right shoulder after he fell 4 weeks ago.

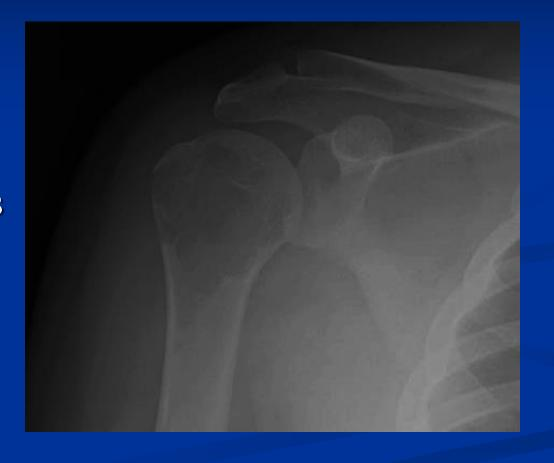



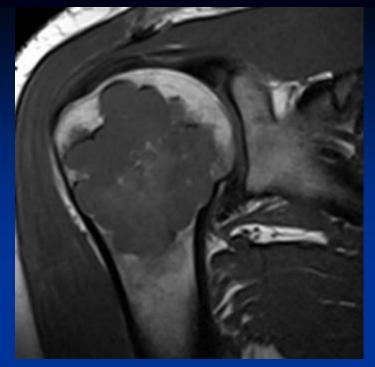

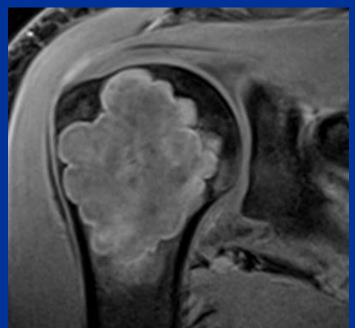

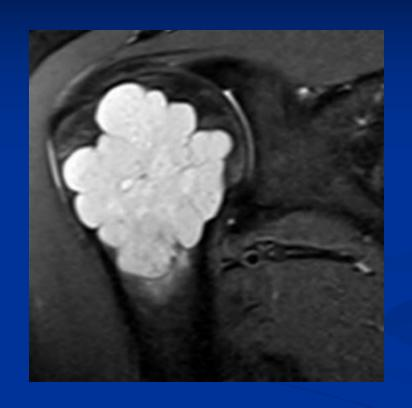



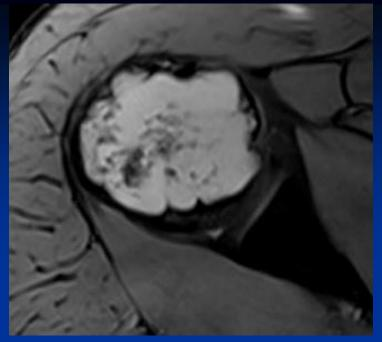

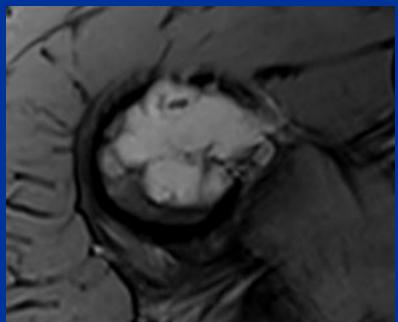

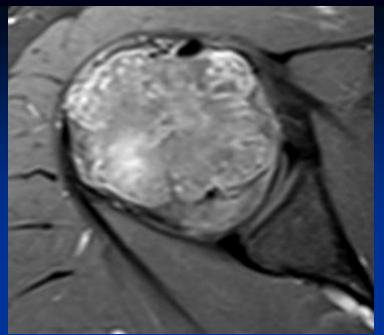

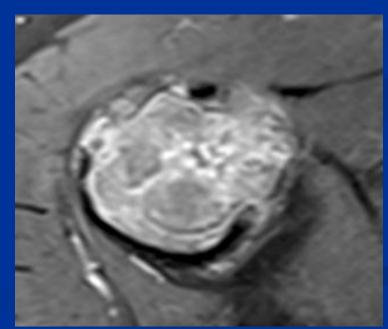

Wittig Orthopedic Oncology



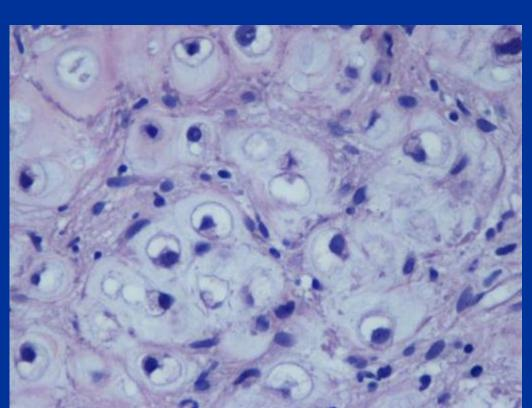

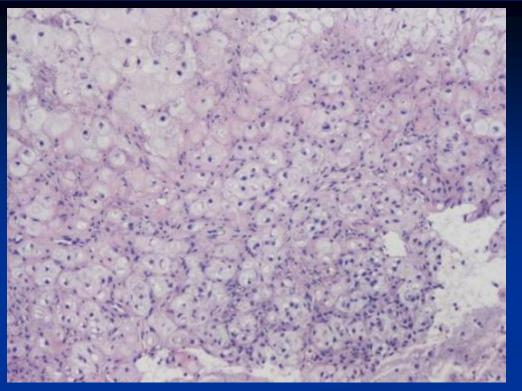



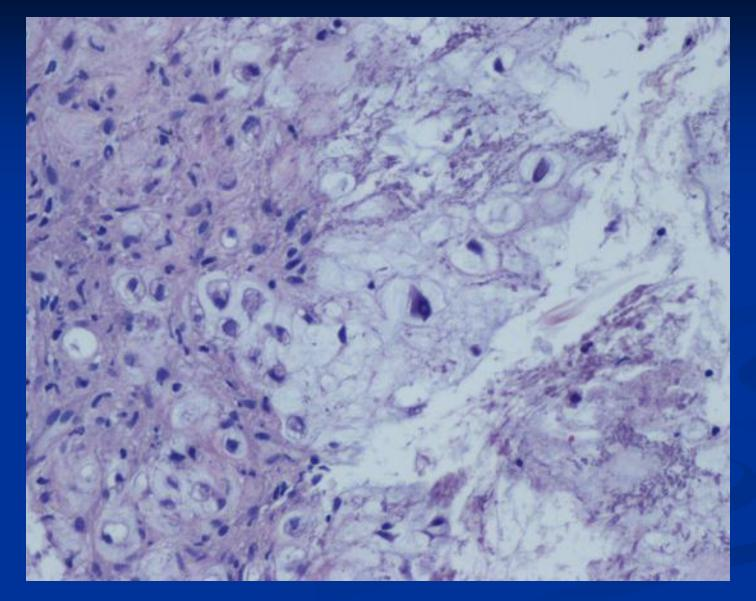



Chondrosarcoma grade 1/3



- 78 yo female
- Fracture of Right proximal humerus while performing PT

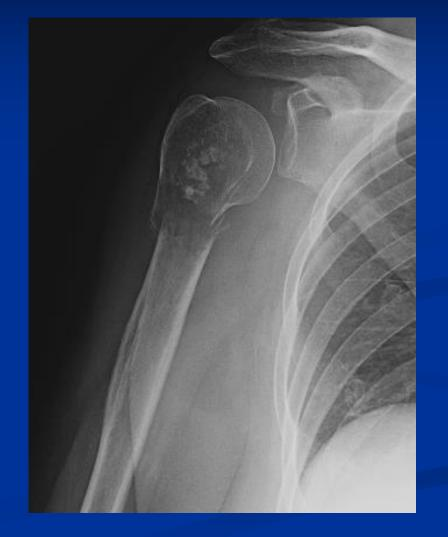



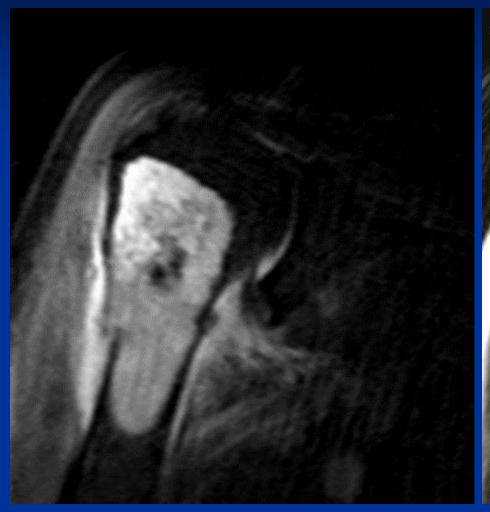

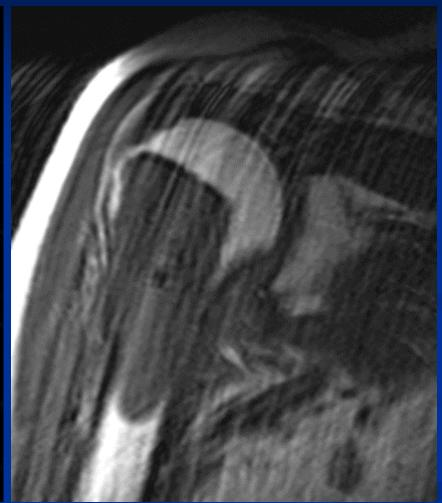



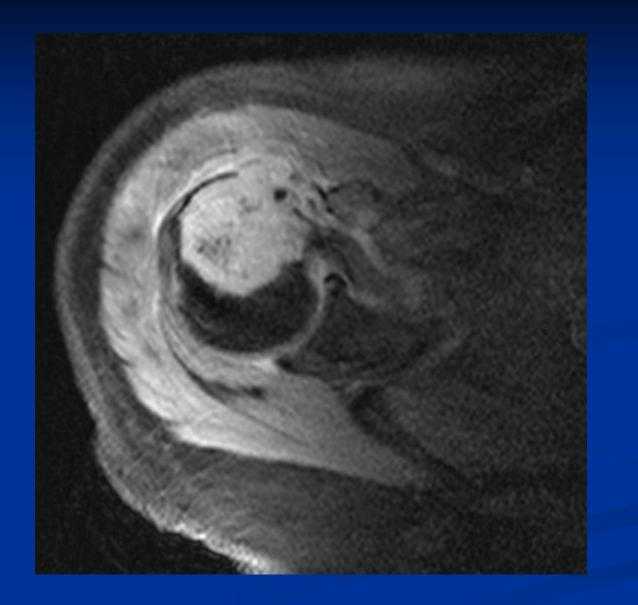



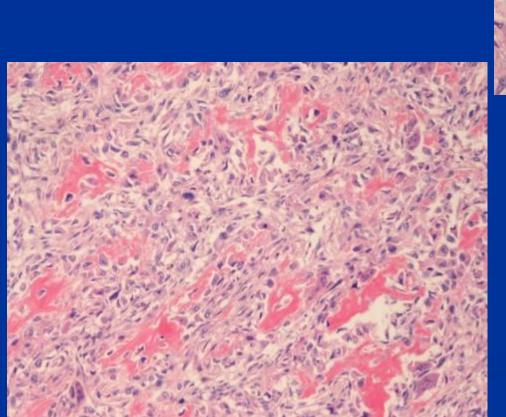

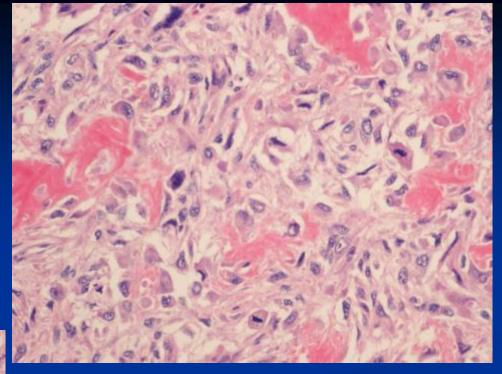



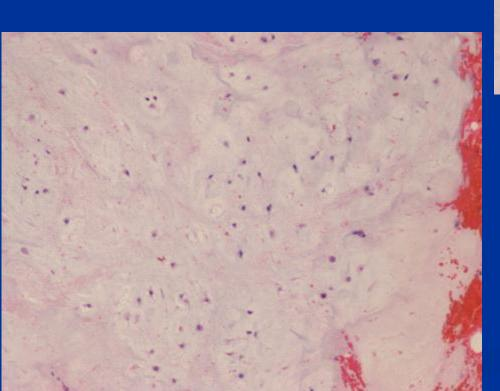

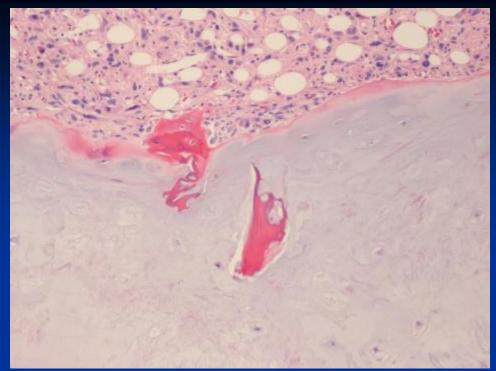



*Diangosis Next

Dedifferentiated Chondrosarcoma



- 22 yo Female
- 6 months of progressive right knee pain

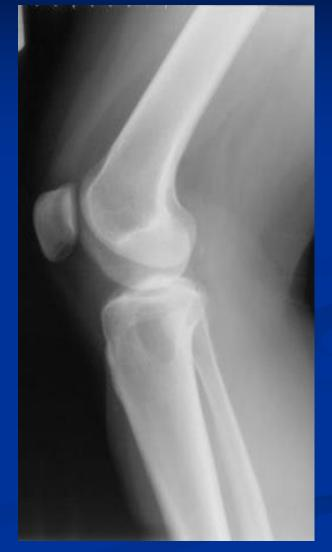



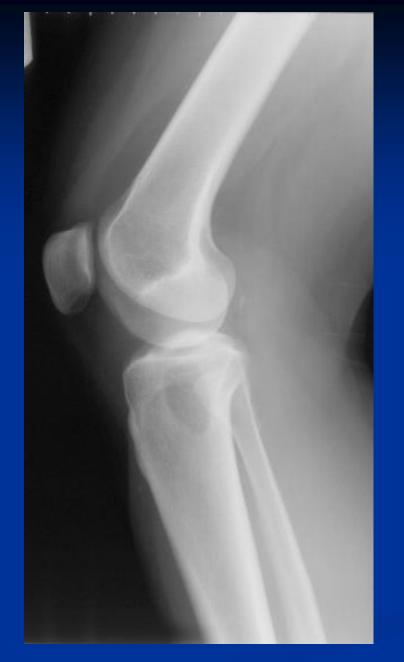

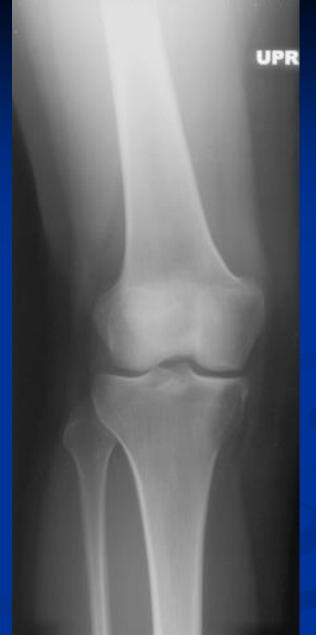

Wittig Orthopedic Oncology



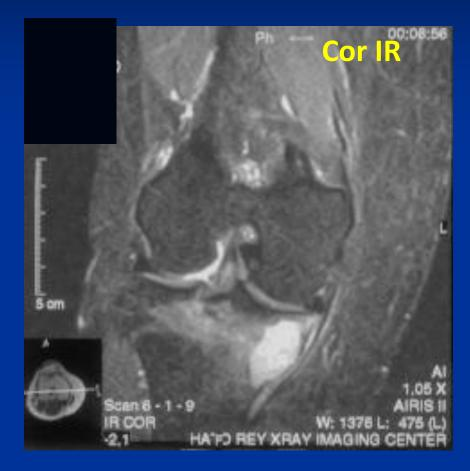

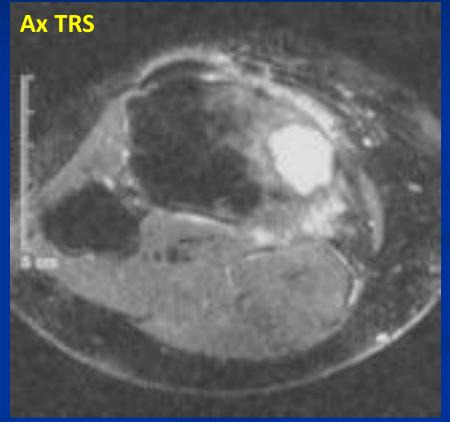



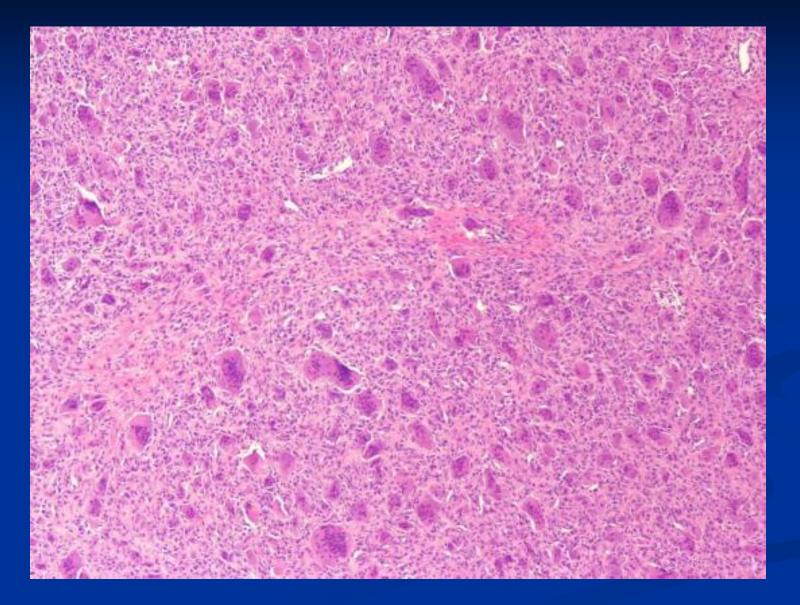



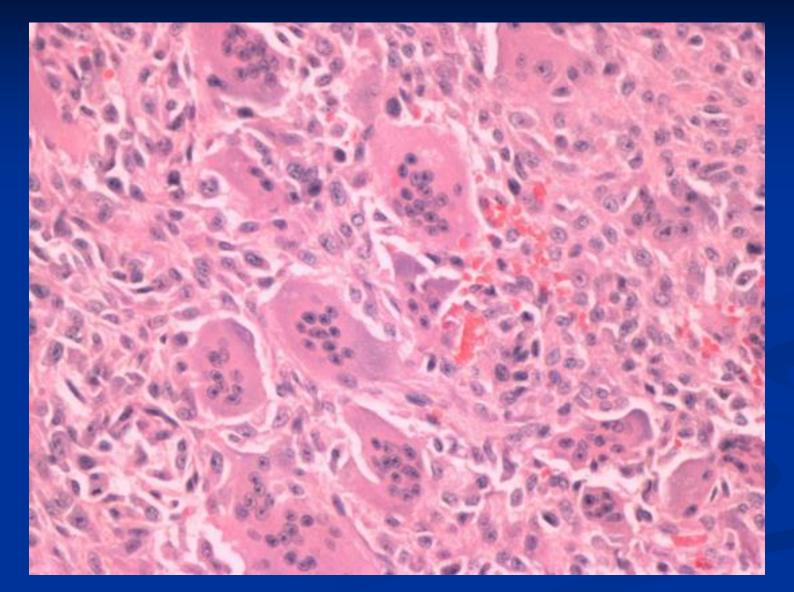



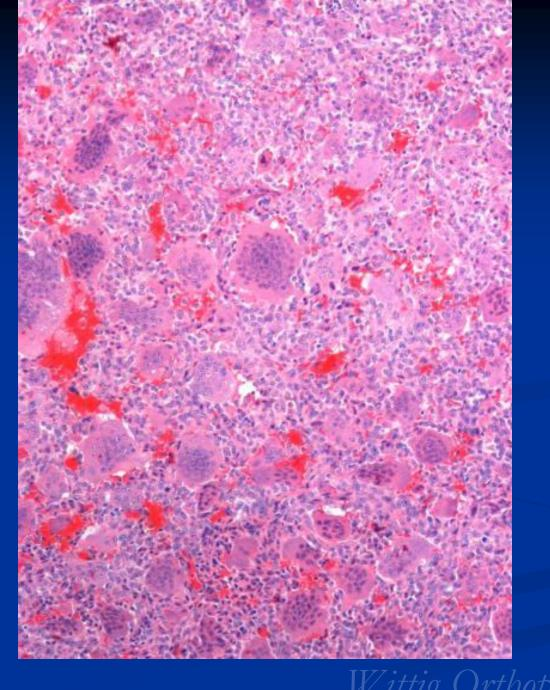



Giant Cell Tumor



- 43 yo Male with L knee pain
- 2 weeks with dyspnea

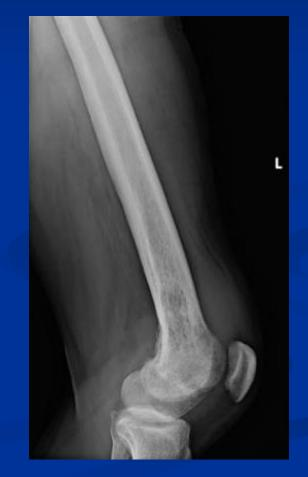

Wittig Orthopedic Oncology



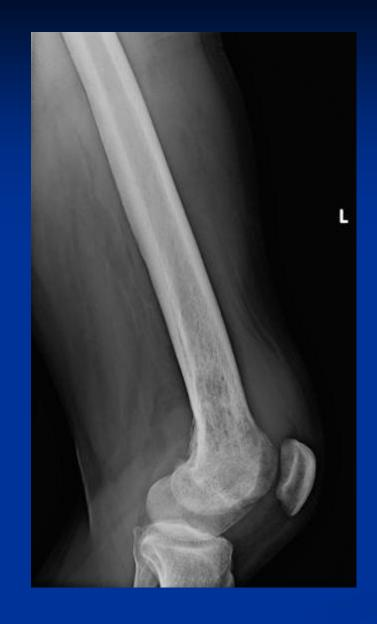

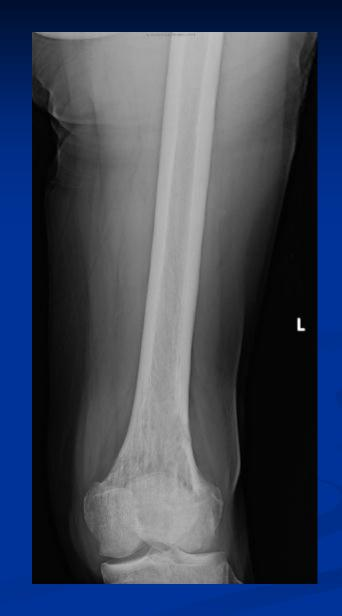

Wittig Orthopedic Oncology



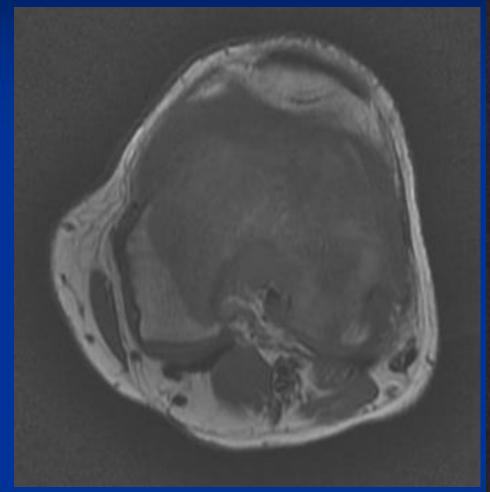

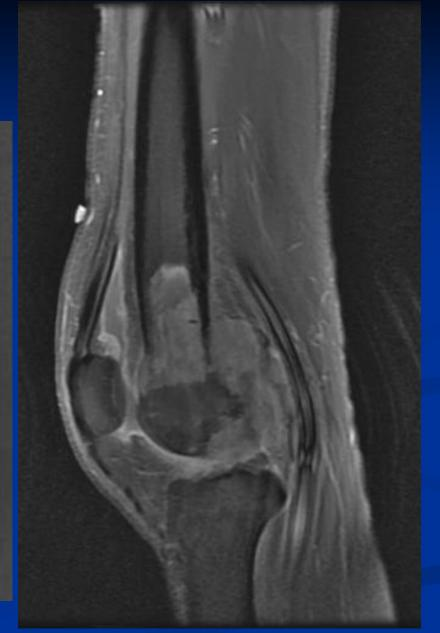

Wittig Orthopedic Oncology



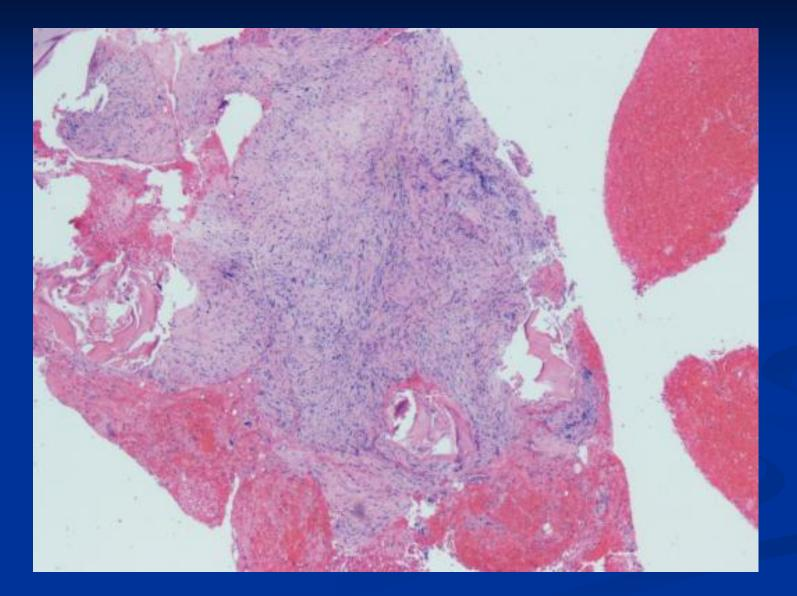



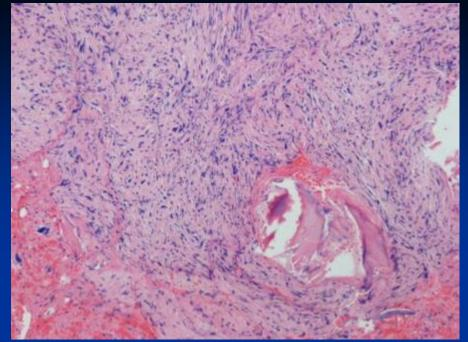

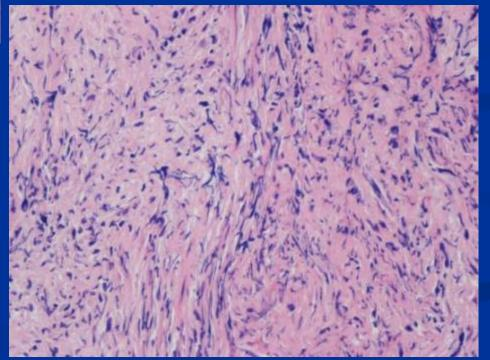



Undifferentiated pleomorphic sarcoma of bone (MFH)



- 8 yo boy
- Pain in the left distal tibia for 4 weeks

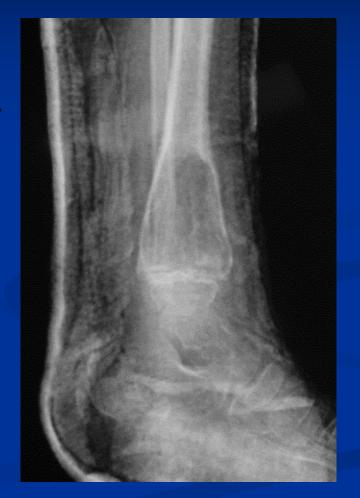



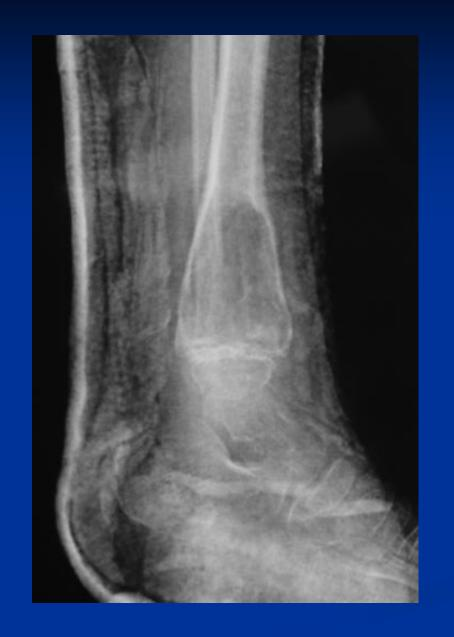

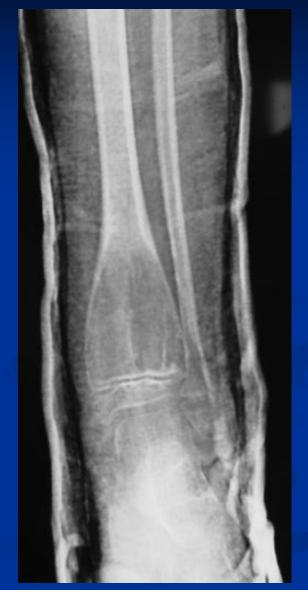

Wittig Orthopedic Oncology



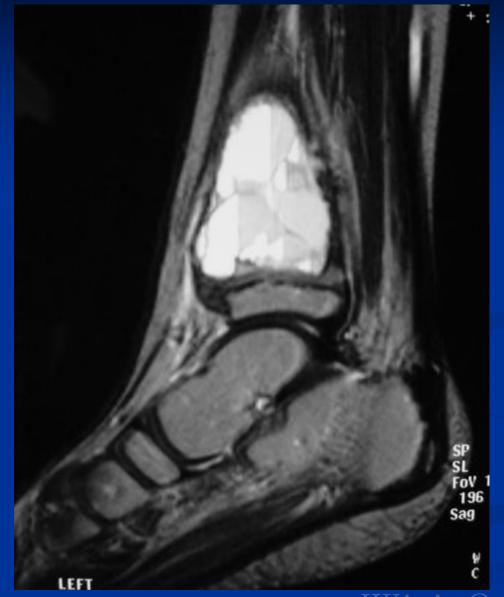



Wittig Orthopedic Oncology

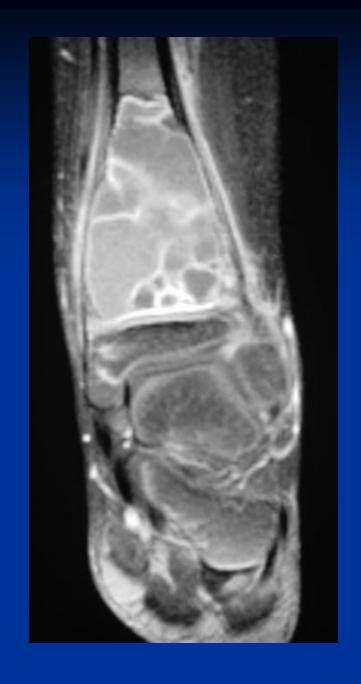

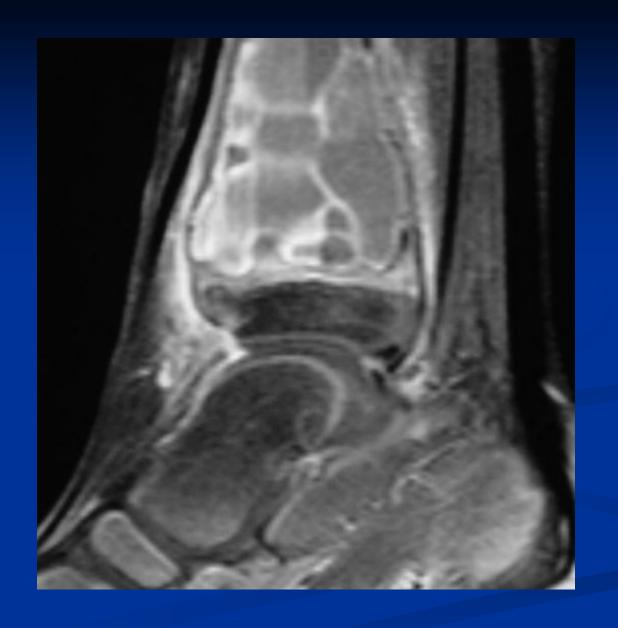



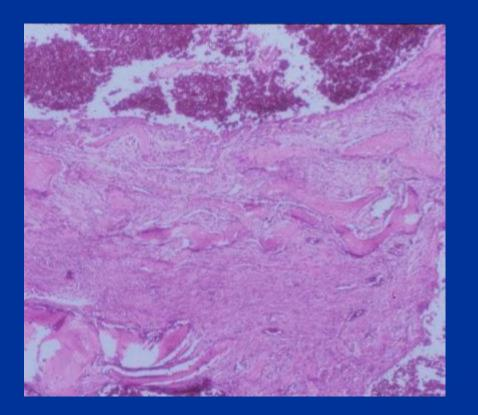

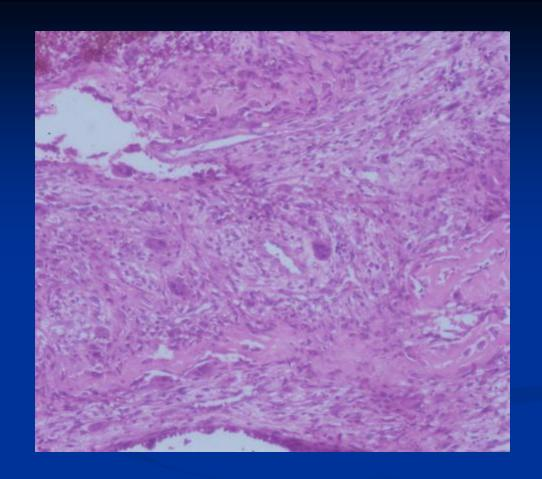



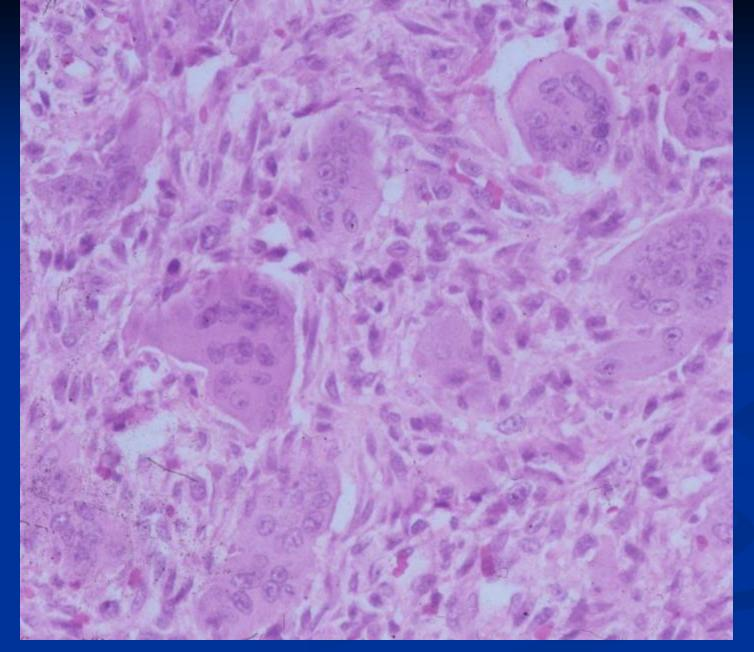



Aneurysmal Bone Cyst



- 8 yo boy
- Pain in the left knee with exercise

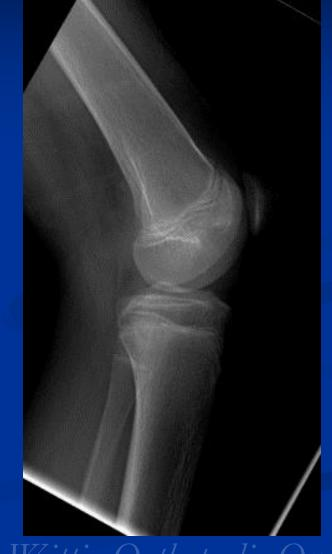

Wittig Orthopedic Oncology



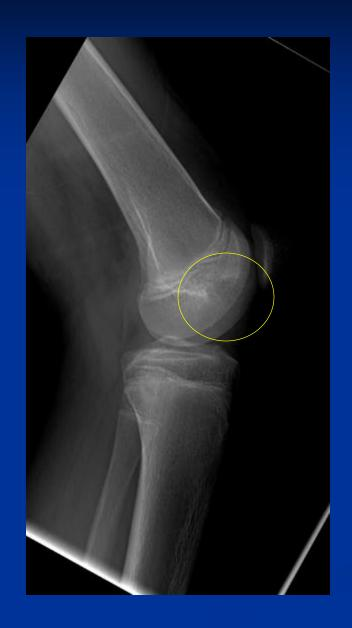

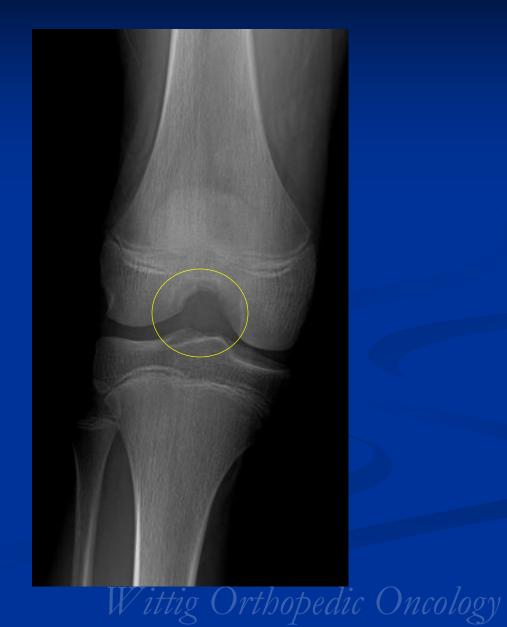



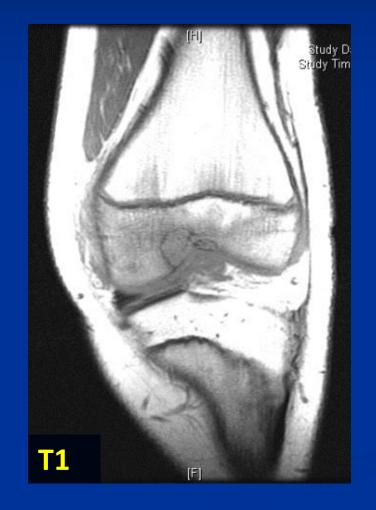

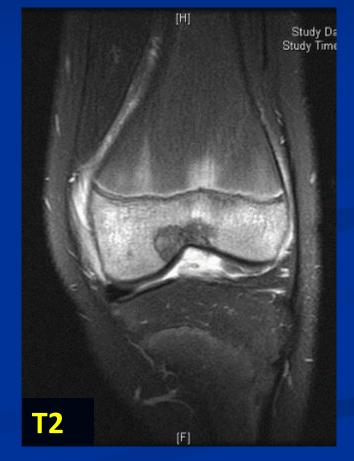

Wittig Orthopedic Oncology



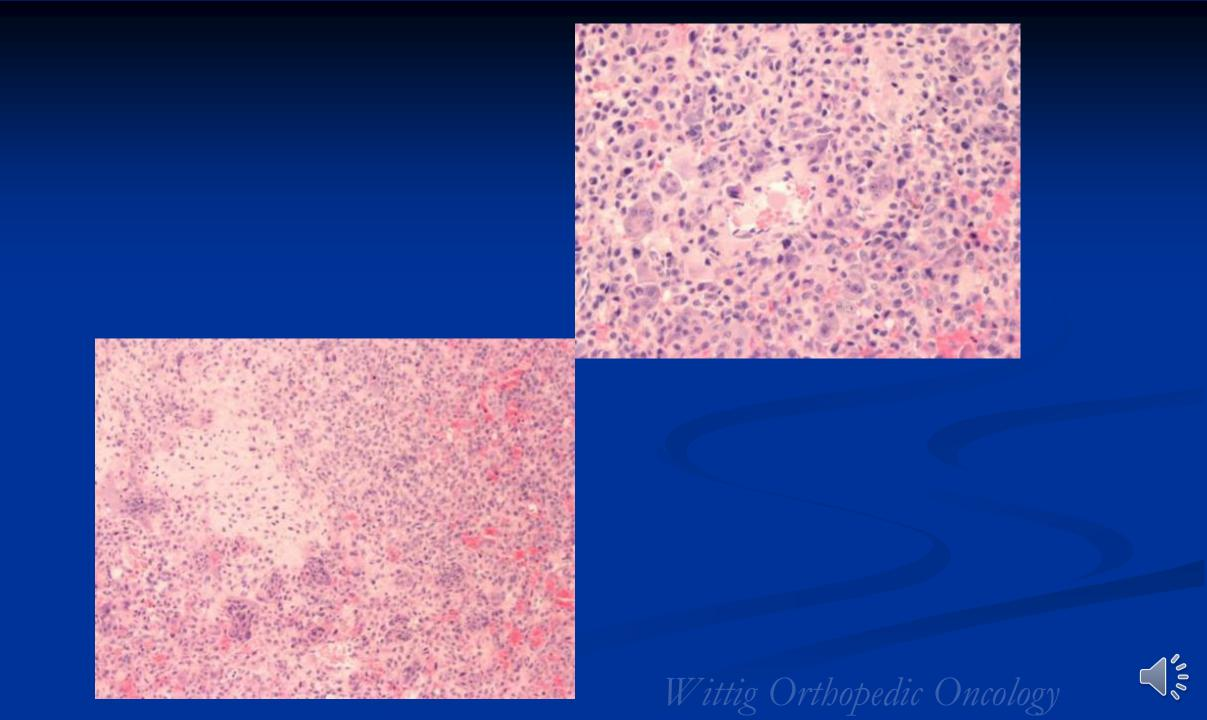

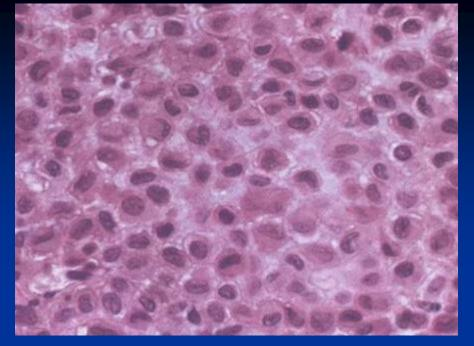

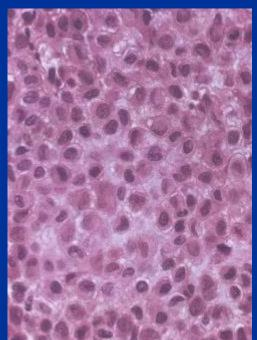

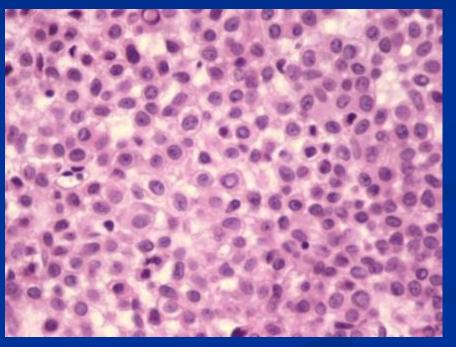



Chondroblastoma



CASE #27

- 5 yo boy
- Redness, swelling in the right thigh.
- Fever for the last week.

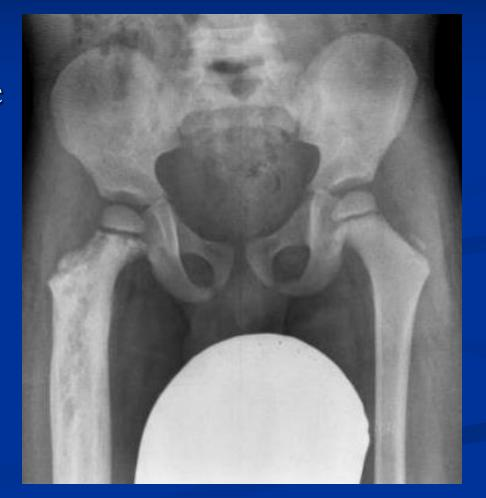



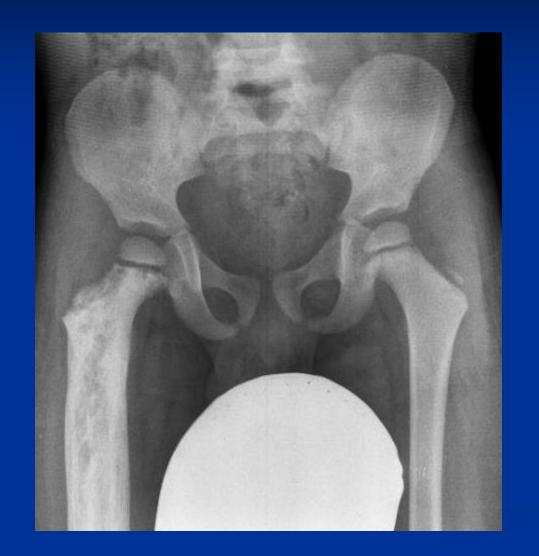

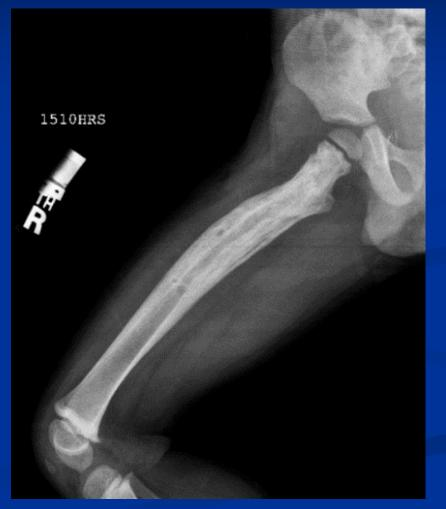

Wittig Orthopedic Oncology



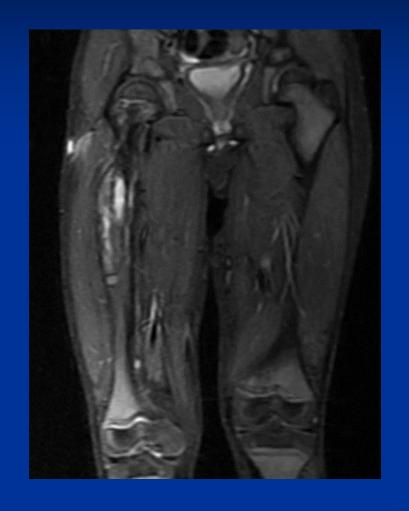

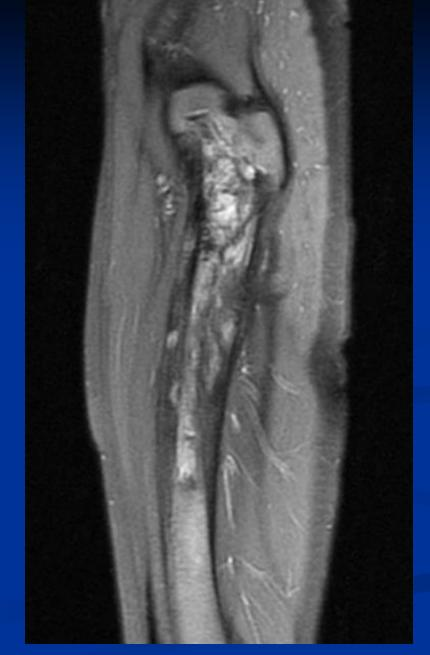

Wittig Orthopedic Oncology



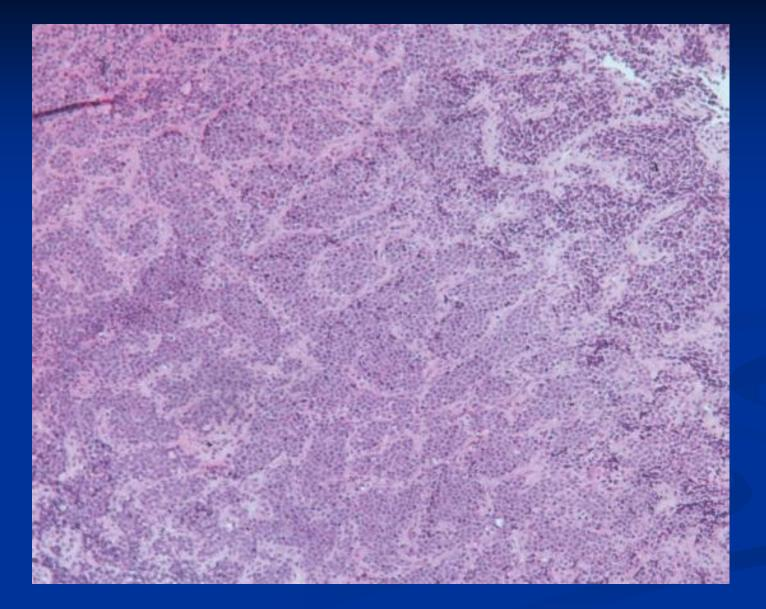



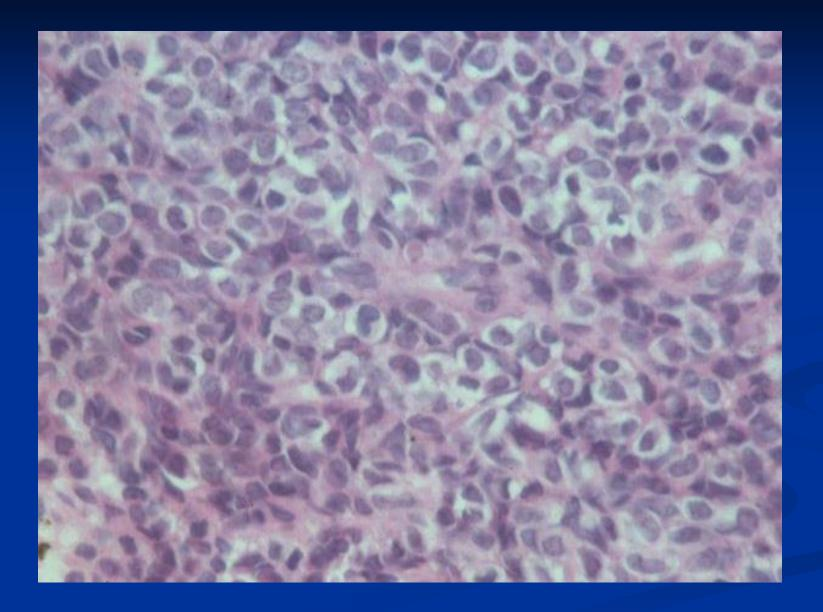



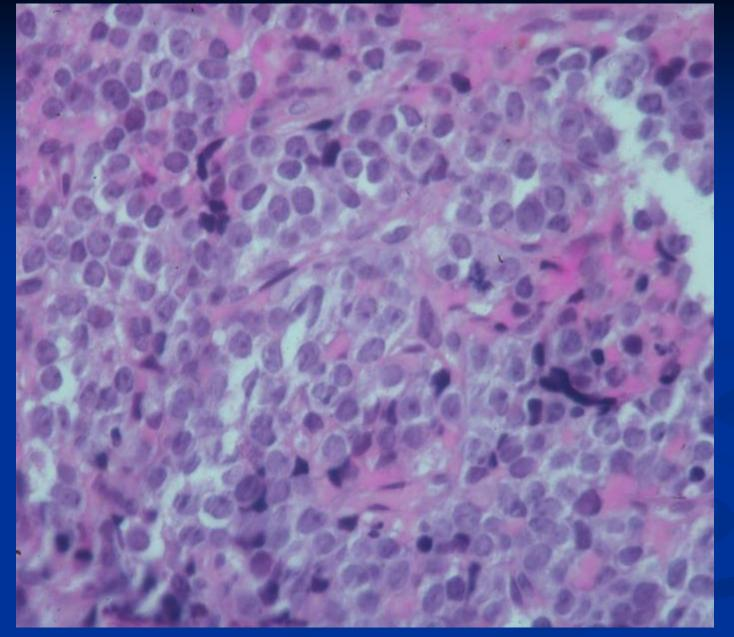



Ewing Sarcoma



CASE #28

- 75 yo male
- Progressive left hip pain

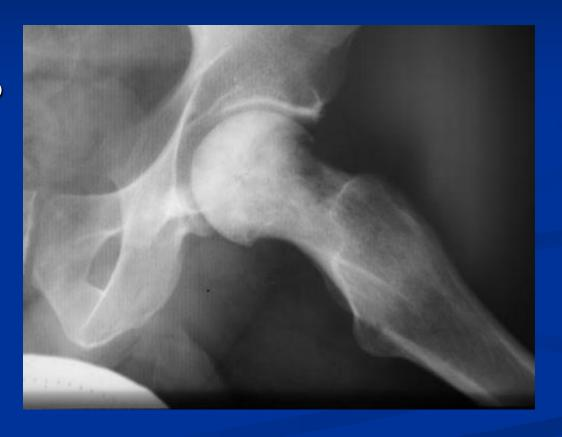



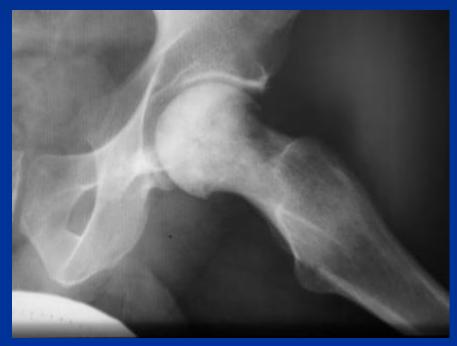

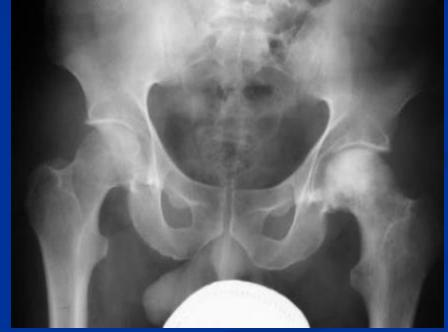



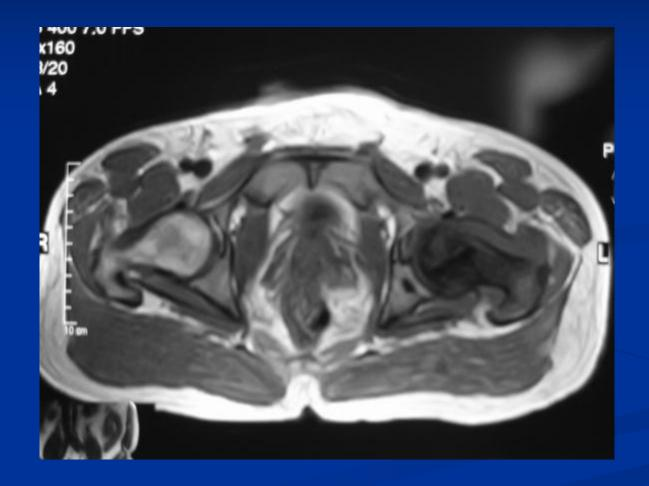



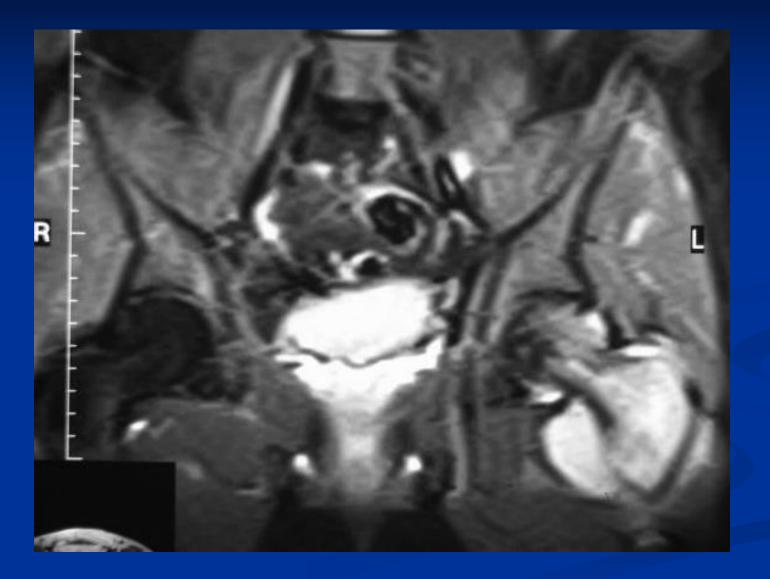



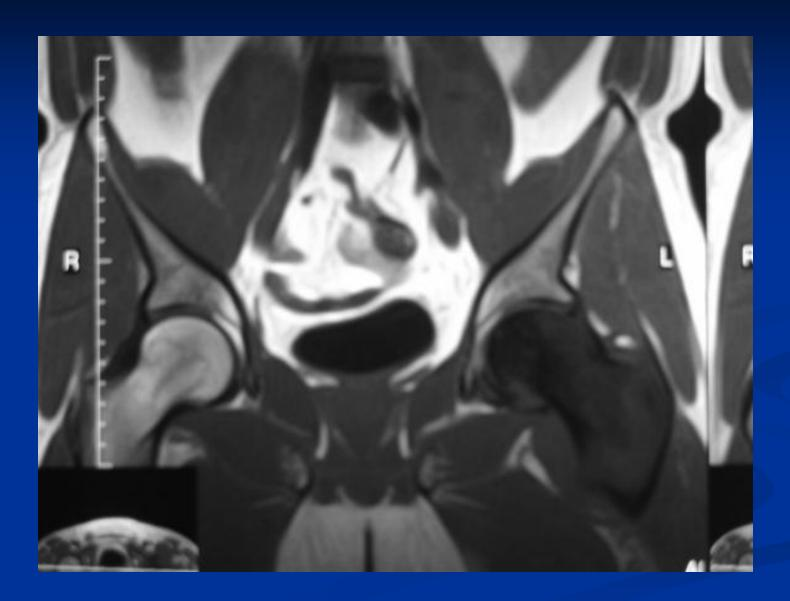



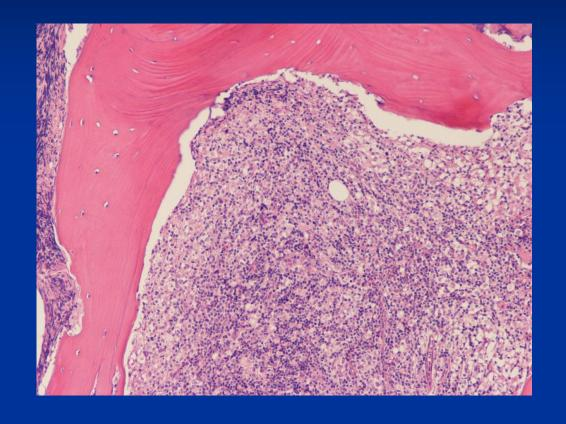

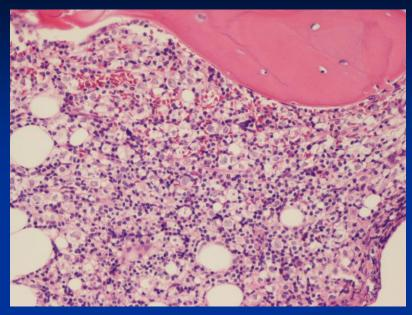

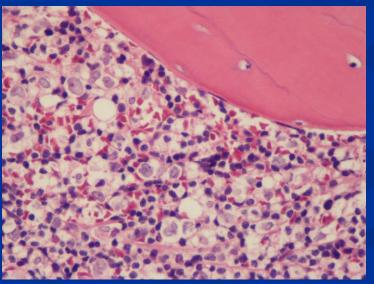

Wittig Orthopedic Oncology



Lymphoma



CASE #29

- 17 yo female
- Painful and enlarging right knee mass for 2 months

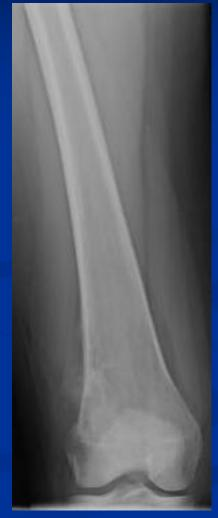





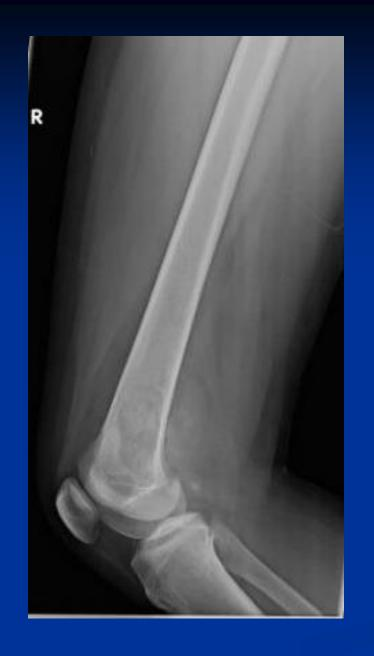

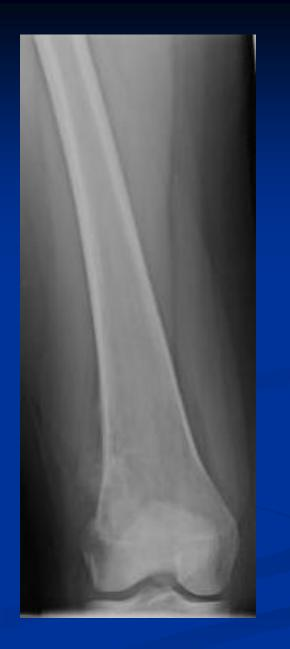



Wittig Orthopedic Oncology

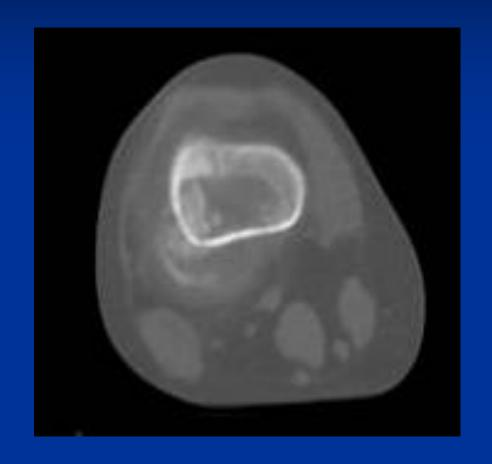

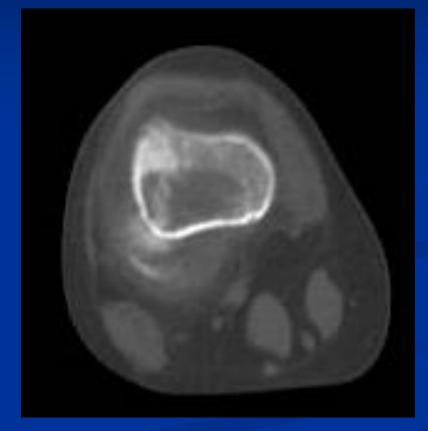



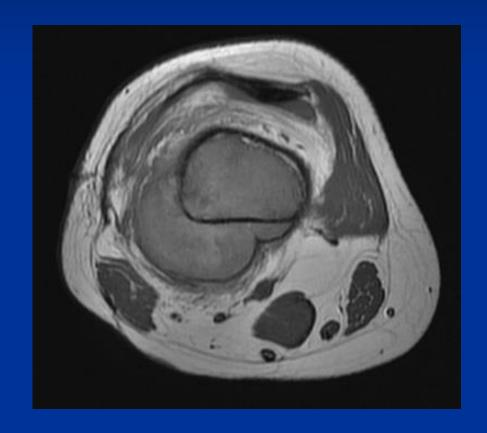

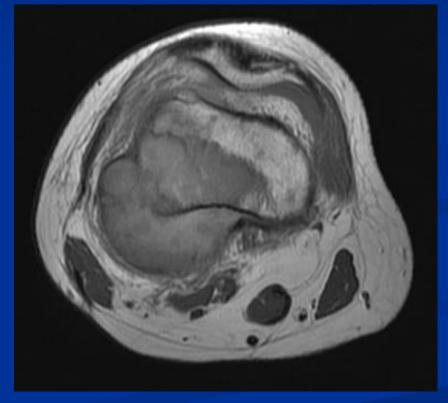



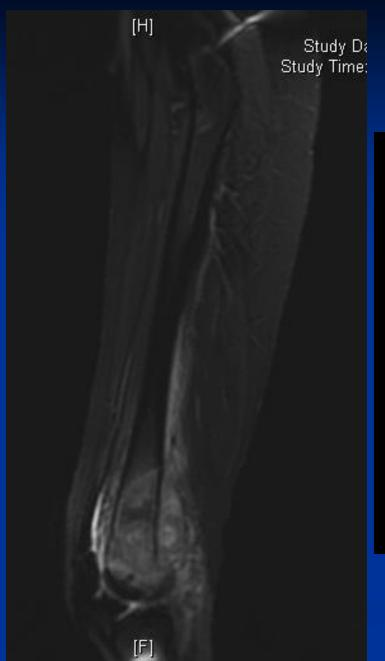

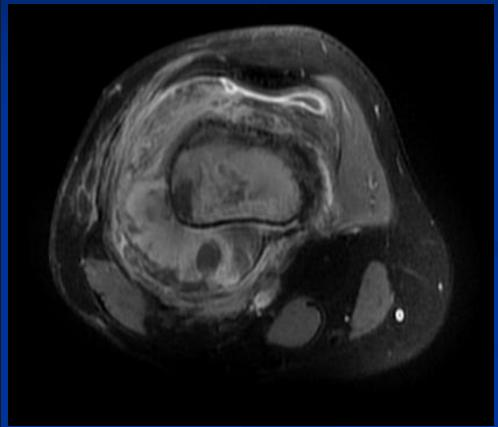



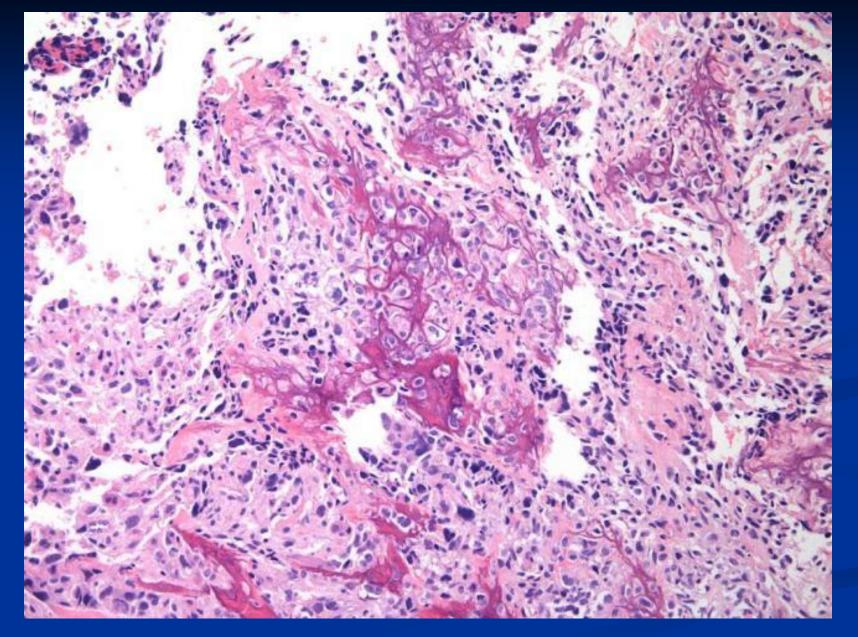



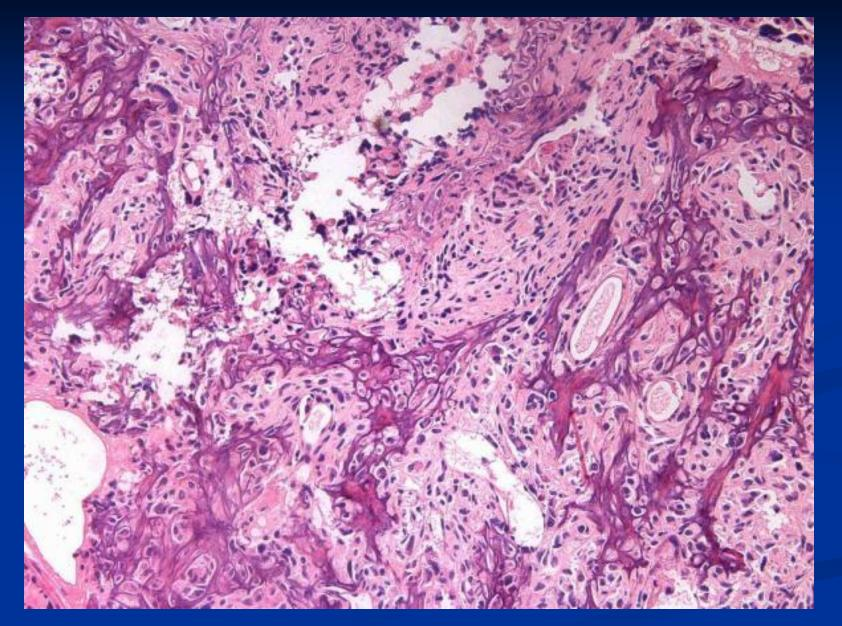



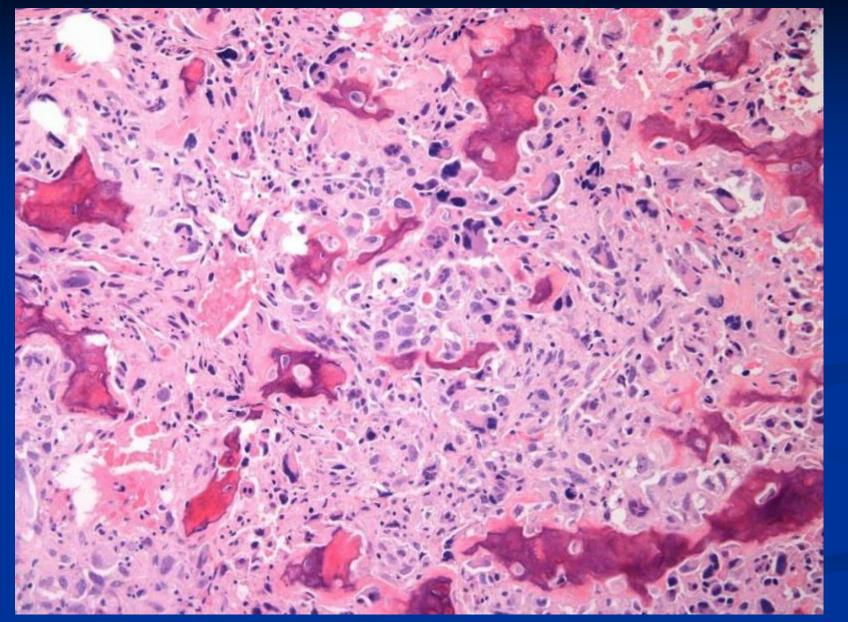



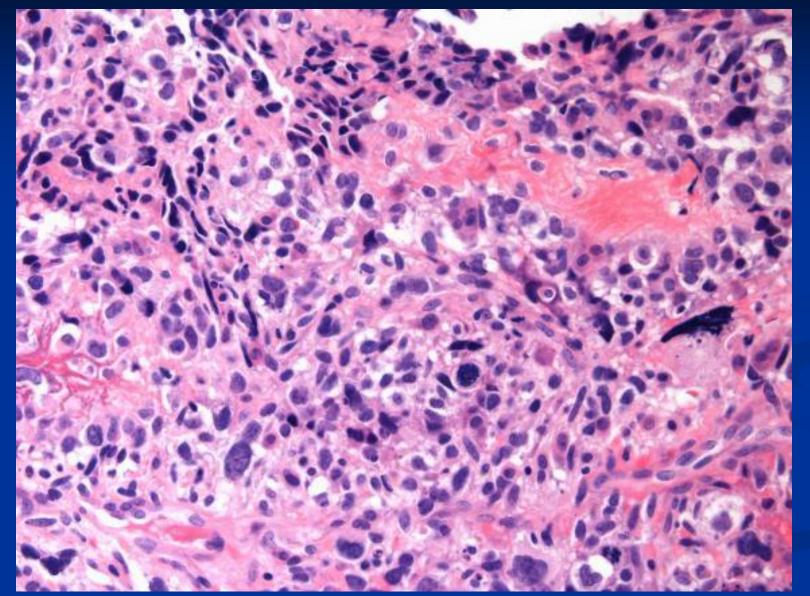



Conventional High Grade Osteosarcoma



Thank You! www.TumorSurgery.org

